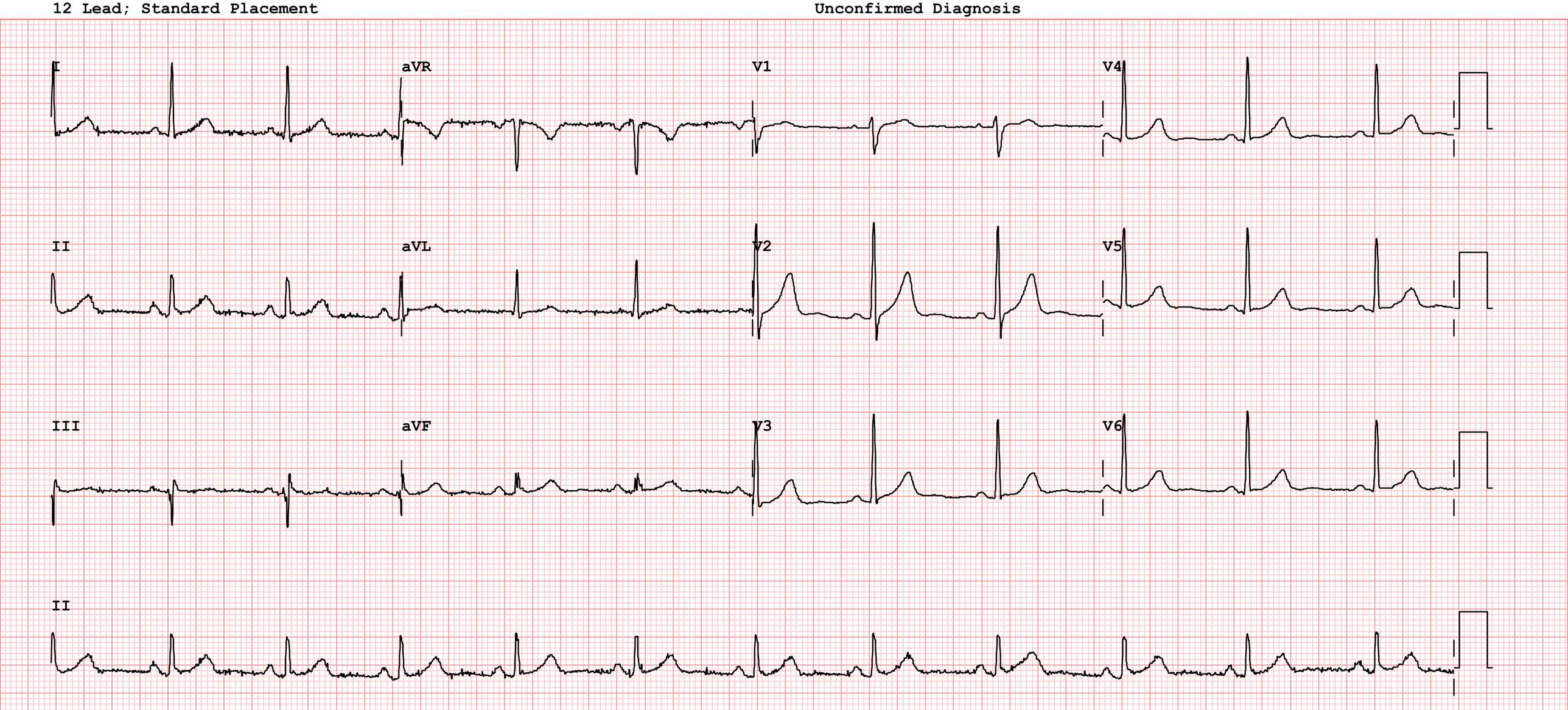
GADDAM VENUGOPAL 21/11/2020 20:13:27

43 Years Male SRINIVASA HEART CENTRE,HNK,WGL.

Rate	70	. SINUS RHYTHM.....normal P axis, V-rate 50- 99
RR	857	. ABNORMAL R-WAVE PROGRESSION, EARLY TRANSITION.....QRS area>0 in V2
PR	134	. ST ELEVATION, CONSIDER INFERIOR INJURY.....ST >0.08mV, II III aVF
QRSD	65	. BASELINE WANDER IN LEAD(S) V4,V5
QT	371	
QTcB	401	
QTcF	391	
--AXIS--		
P	47	
QRS	32	
T	46	

- ABNORMAL ECG -

12 Lead; Standard Placement Unconfirmed Diagnosis



Device: Speed: 25 mm/sec Limb: 10 mm/mV Chest: 10.0 mm/mV F 60~ 0.15-150 Hz 100B CL P?